

## Current status of *Helicobacter pylori* association with haematological and cardiovascular diseases: A mini review

Jibran Sualeh Muhammad,<sup>1</sup> Syed Faisal Zaidi,<sup>2</sup> Sheikh Abdul Saeed,<sup>3</sup> Muhammad Ishaq<sup>4</sup>

### Abstract

*Helicobacter pylori* infection is considered the most commonly prevalent gastrointestinal pathogen where it manages to survive despite the hostile environment of human stomach, leading to various gastric diseases including gastric cancer. Due to the chronic inflammatory state induced by *H. pylori* and its interaction with host immune system have diverted researchers to investigate its correlation with systemic diseases outside of the gastrointestinal tract. This literature review was done to explore the association of *H. pylori* infection with haematological and cardiovascular diseases. We used medical subject heading (MeSH) terms "*Helicobacter pylori*" with "inflammation," "haematological diseases," "coronary heart diseases" or "vascular diseases" to search PubMed database. All relevant studies identified from 2005 to 2015 were included. As many of the studies are small-scale or showed weak association, further studies are needed to address the role of *H. pylori* in pathogenesis of haematological and cardiovascular diseases.

**Keywords:** *Helicobacter pylori*, Iron deficiency anaemia, Thrombocytopenia, Coronary heart disease, Host-immune response.

### Introduction

*Helicobacter pylori* (*H. pylori*) infects more than 50% of the world's human population and the bacterium is highly adaptive to the gastric mucosa.<sup>1</sup> *H. pylori* damages the underlying gastric mucosa and initiate a chronic inflammatory reaction by adhering to the gastric epithelium which further extends gastric tissue injury. *H. pylori* cytotoxin-associated gene A (CagA) translocation via type IV secretion system into the gastric epithelial cells induces high levels of inflammatory cytokines such as

tumour necrosis factor-alpha (TNF- $\alpha$ ), interleukin (IL)-6, IL-10 and IL-8. *H. pylori* infection in the stomach can also affect the development of various diseases outside the stomach by eliciting host immune response against the pathogen binding and chronic inflammation. The *H. pylori* vacuolating cytotoxin A (VacA) protein can interact with lymphocytes, resulting in blockage of IL-2-mediated T cell proliferation.<sup>2</sup> This lymphocyte inhibition and chronic infection along with the systemic diffusion of various pro-inflammatory cytokines might influence the remote organs and result in extra-gastric inflammatory disease manifestations.

This review was planned to summarise the published literature from 2005 to 2015. We used medical subject headings (MeSH) terms such as "*Helicobacter pylori*" with "inflammation," "haematological diseases," "Heart diseases" or "vascular diseases" to search PubMed database. All relevant studies identified were included based on study sample size and journal credibility. Studies pertaining to specific disease association related to *H. pylori* infection were described according to various subheadings as below:

### Haematological Diseases

#### Immune Thrombocytopenia Purpura

Immune thrombocytopenia purpura, also known as idiopathic thrombocytopenic purpura (ITP), is an autoimmune disease defined as isolated low blood platelet count ( $<100 \times 10^9/L$ ) and an increased risk of mucocutaneous bleeding without any apparent cause.<sup>3</sup> Systemic reviews found no difference in the prevalence of *H. pylori* in adult ITP to un-infected patients, but the prevalence of *H. pylori* in children with ITP varied widely among different populations.<sup>4,5</sup> First report on *H. pylori* association with haematological disorders, such as ITP, was described over two decades ago. Since then several studies from places such as Turkey, Italy and Japan had reported cases of patients suffering from ITP showed normalising platelet count after successful eradication of *H. pylori*.<sup>6,7</sup> A consolidated review of worldwide case series analysed a total of 1410 *H. pylori*-infected ITP patients out of which 56.9% showed recovery in platelet count to normal after successful *H. pylori* eradication.<sup>8</sup>

<sup>1</sup>Department of Biological and Biomedical Sciences, Faculty of Health Sciences, The Aga Khan University, Karachi, Pakistan & Department of Gastroenterology and Hematology, Faculty of Medicine, University of Toyama, Sugitani 2630, Toyama, Japan, <sup>2,3</sup>Department of Basic Medical Sciences, College of Medicine, King Saud bin Abdulaziz University of Health Sciences, Jeddah, Kingdom of Saudi Arabia, <sup>4</sup>Department of Internal Medicine, Jinnah Medical College Hospital, Korangi, Karachi, Pakistan.

**Correspondence:** Syed Faisal Zaidi. Email: sfaisalhz@gmail.com



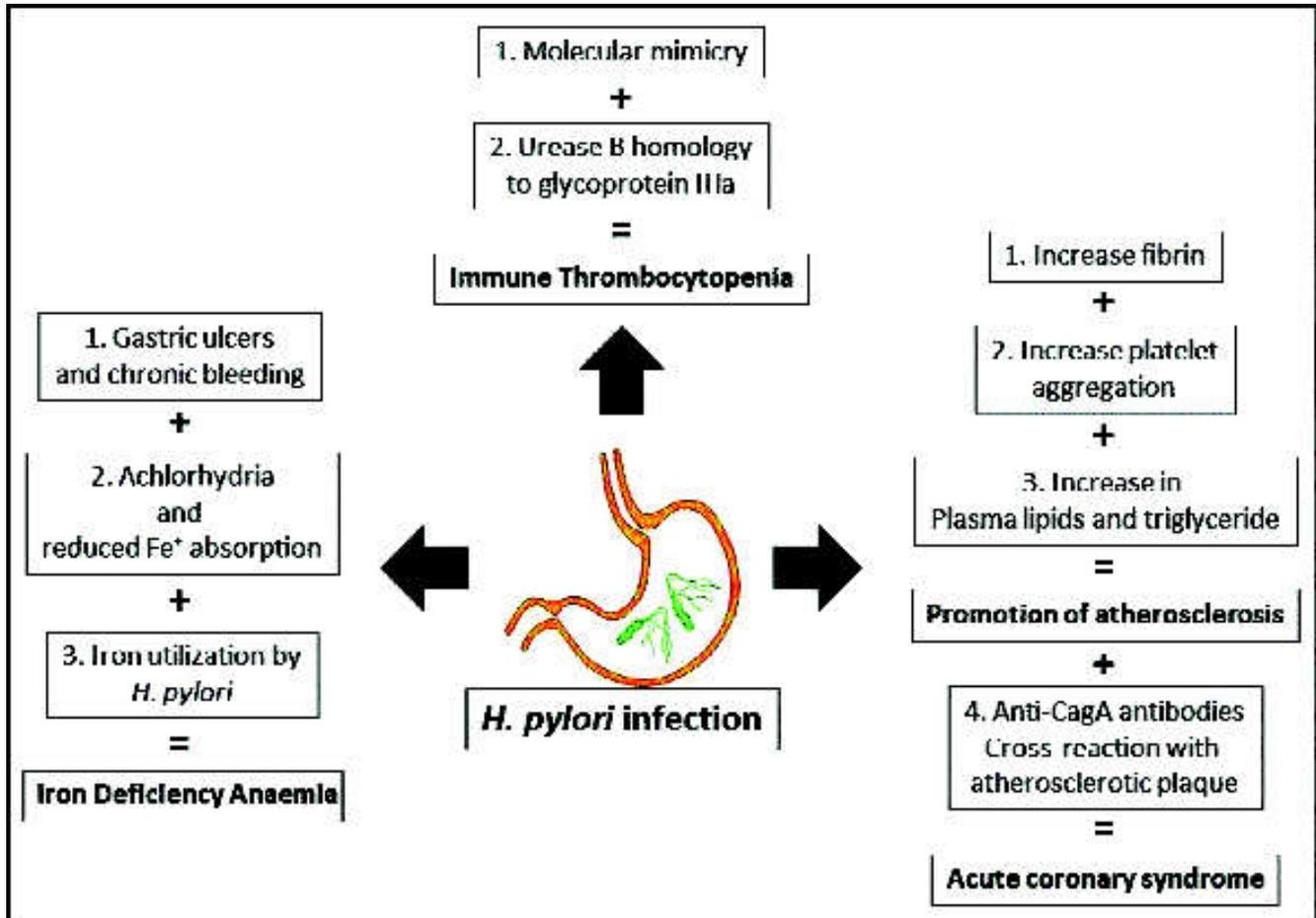

**Figure:** Pathogenic mechanisms proposed by previous studies to explain the role of *Helicobacter pylori* in association with haematological and cardiovascular diseases.

Also, another systemic review involving more than 1500 patients reported positive platelet count response following *H. pylori* eradication.<sup>9</sup> Several hypotheses had been proposed to explain the role of *H. pylori* in ITP development (Figure). This includes molecular mimicry between antigens and homology of *H. pylori* Urease B with platelet surface glycoprotein IIIa leading to platelet destruction, but the exact mechanism is not completely understood.<sup>6</sup> These studies so far support detection and eradication of *H. pylori* as clinically worthwhile approach in all ITP patients. Also, *H. pylori* eradication in chronic ITP patients has been recommended by the Second Asia-Pacific Consensus Guidelines for *H. pylori* infection.<sup>10</sup>

### Anaemia Due to Iron Deficiency

Iron deficiency anaemia (IDA) is an anaemia caused due to very low levels of body stores of iron leading to impaired erythropoiesis. Peripheral blood smear shows hypochromic, microcytic red blood cells. Iron deficiency is the most common cause of anaemia usually due to

nutritional deficiency, severe menstrual blood loss or gastrointestinal bleeding.<sup>11</sup> The role of *H. pylori* infection in the pathogenesis of iron restricted anaemia is already validated and more than 60% of the patients showed complete recovery from anaemia only after successful *H. pylori* eradication.<sup>12</sup> A study by Monzon et al. performed on Spanish adults suffering with chronic IDA showed that 38% patients were infected with *H. pylori*. In those patients, anaemia was resolved and iron levels returned to normal after 6 to 12 months of complete *H. pylori* eradication.<sup>13</sup> In children, *H. pylori* infection was associated with low levels of mean corpuscular haemoglobin (MCH) along with lower mean corpuscular value (MCV). In that study, authors also reported that *H. pylori* infection status was an indicator of low haemoglobin and ferritin levels.<sup>14</sup> Zuberi et al.<sup>15</sup> evaluated and compared levels of haemoglobin, ferritin and vitamin B12 in patients from Civil Hospital, Karachi, undergoing gastrointestinal (GI) endoscopy according to *H. pylori* infection status. In this study, the authors confirmed that

H. pylori infection was associated with significantly low levels of haemoglobin, ferritin and vitamin B12.<sup>15</sup>

H. pylori might be able to cause iron deficiency by several mechanisms such as increased loss of iron due to active haemorrhage secondary to gastritis, peptic ulcer or gastric cancer; chronic pangastritis resulting in achlorhydria and reduced iron absorption; reduced ascorbic acid or iron utilisation by H. pylori itself for colonisation.<sup>16</sup> However, the exact association of H. pylori with the development of IDA is still not fully understood. Hepcidin, which is released by hepatocytes, is an essential regulator of iron metabolism and an acute phase reactant. Elevated serum levels of hepcidin increases the breakdown of iron transporter protein, ultimately inhibiting iron uptake. Moreover, increased levels of serum pro-hepcidin were reported in H. pylori infected anaemia patients.<sup>17</sup> Furthermore, recent studies also showed that serum hepcidin was elevated in H. pylori-infected patients and the levels were normalised after H. pylori eradication.<sup>18,19</sup>

### Other Haematological Associations

Several other haematological diseases had also been associated with H. pylori infection, such as antiphospholipid syndrome, autoimmune neutropenia, mucosa-associated lymphoid tissue (MALT) lymphoma, myelodysplastic syndrome, plasma cell dyscrasias and Schönlein-Henoch Purpura.<sup>8,20</sup> H. pylori infection can stimulate conditioning of polyclonal B lymphocytes and gastric MALT lymphoma formation through antibody production. Although the stomach is normally devoid of mucosal lymphoid tissue, MALT type acquired tissue can develop during chronic H. pylori infection.<sup>21</sup> However, except for the MALT lymphoma, the exact mechanism by which H. pylori is responsible for pathophysiology of these other diseases is still unclear and might be linked to the host response against the bacteria-related factors.

### Cardiovascular Diseases

#### Coronary Heart Disease

Coronary heart disease (CHD), or ischaemic heart disease, is an inadequate blood supply to the myocardial muscles due to narrowing or obstruction of the coronary arteries caused by atherosclerosis plaque formation. Many researchers have investigated epidemiological and pathophysiological relationship between CHD and H. pylori infection. Liu et al. performed a meta-analysis by selecting 26 case-control studies and more than 5,000 myocardial infarction (MI) patients to estimate risk of MI by H. pylori infection. They verified a significant relationship between H. pylori infection and an increased risk of MI, especially in patients of younger age.<sup>22</sup> A

retrospective cohort study by Lai et al. randomly selected 17,075 H. pylori-infected participants from Taiwan National Health Insurance Research Database and for the comparison group 68,300 participants from the general population free of H. pylori infection frequency-matched by age, gender, and index year. They demonstrated that H. pylori infection significantly increases the risk of acute coronary syndrome, and the risk of developing coronary syndrome in H. pylori-infected patients increased with the presence of any comorbidity.<sup>23</sup> However, several prospective and case-control studies showed that the association between acute MI and H. pylori infection is confounded significantly by the presence of other risk factors, such as hypertension, diabetes etc.<sup>24</sup> Such heterogeneous and conflicting studies make it difficult to reach a clear conclusion.

H. pylori infection can stimulate leukocytes to release a substance which is able to convert circulating fibrinogen into fibrin, increasing blood coagulation. H. pylori is also able to interact with platelet glycoprotein Ib, L-selectin and P-selectin via binding to von Willebrand factor, inducing platelet aggregation. Some studies proposed that H. pylori can cause increased thrombogenesis by increasing levels of lipids, triglyceride, TNF and IL-6 in the plasma; subsequently all of these will cause inflammation and promote clot formation at the site of a previous atherosclerotic lesion.<sup>25</sup> The antibodies against H. pylori proteins are capable of recognising host proteins located inside the atherosclerotic plaque triggering an acute coronary syndrome by destabilising an atherosclerotic plaque as a result of inflammation.<sup>26</sup> Also, H. pylori can directly invade macrophages and reach the vascular site away from its primary colonisation site affecting the vascular wall surface and the cytoplasm of endothelial cells, which is evident by the presence of H. pylori deoxyribonucleic acid (DNA) in the atheroma plaques.<sup>27</sup> A study by Rozankovic et al. reported a cross-reaction between anti-CagA antibodies and peptides of atherosclerotic carotid arteries. Furthermore, the anti-CagA antibodies can also recognise antigens located inside the coronary atherosclerotic plaque of patients with CHD.<sup>28</sup> These studies led to a conclusion that the infection by H. pylori CagA-positive strains in patients with classic cardiovascular risk factors increases the risk of acute coronary syndrome.

### Other Vascular Diseases

CagA-positive H. pylori infection association with non-cardioembolic ischaemic stroke has also been investigated.<sup>29</sup> A study by Wasay et al.<sup>30</sup> followed a group of patients with H. pylori gastritis over a period of time to identify the risk of non-cardioembolic stroke. In this study,

the gastritis patients with and without *H. pylori* infection were included from the department of Medicine, Aga Khan University, Karachi. During the two-year follow-up, 3 out of 162 patients (1.85%) with *H. pylori*-associated gastritis had stroke. Also, hypertension was more commonly seen in *H. pylori* group.<sup>30</sup> It is possible that *H. pylori* infection might stimulate an increase in IL-18 levels within carotid artery intima, increasing atherosclerotic susceptibility. Also, *H. pylori* activates platelets and can affect the coagulation process.<sup>31</sup> Chen et al. in their study, concluded that only a small subclass of patients with non-cardioembolic ischaemic stroke are affected by CagA-positive *H. pylori* infection.<sup>32</sup> Moreover, many other studies have shown a potential relationship of *H. pylori* infection in the occurrence of pre-eclampsia, a hypertensive and coagulative disorder.<sup>33</sup> Anti-CagA antibodies are able to recognise  $\beta$ -actin of cytotrophoblast cells and affect their invasiveness.<sup>34</sup> Furthermore, high *H. Pylori* infection prevalence was observed in patients with migraine; and after complete *H. pylori* eradication, patients showed considerable clinical improvement.<sup>35</sup>

## Conclusion

Studies conducted over the last decade or so fully validated the role of *H. pylori* in some haematological diseases. Due to these findings, *H. pylori* eradication is included in the guidelines for the management of ITP and IDA. Therefore, we recommend that physicians should evaluate *H. pylori* infection status in all patients with haematological diseases and eradication should be performed in positive cases. However, the relationship between *H. pylori* and cardiovascular diseases is still unclear. A strong link between coronary heart diseases and infection with *H. pylori* CagA+ strains has been reported, but as CagA is capable of triggering strong host inflammatory response, there is a possibility of induction of atherosclerosis and coronary heart disease due to such chronic inflammatory state. To establish certain role of *H. pylori* infection in association with cardiovascular diseases, more studies are required. However, the polymorphism in host genetic factors and the geographical diversity of *H. pylori* strains must be taken into consideration before designing these new studies.

**Disclaimer:** None.

**Conflict of Interests:** None.

**Source of Funding:** None.

## References

- Muhammad JS, Zaidi SF, Sugiyama T. Epidemiological ins and outs of *Helicobacter pylori*: a review. *J Pak Med Assoc* 2012; 62: 955-9.
- Muhammad JS, Sugiyama T, Zaidi SF. Gastric pathophysiological ins and outs of *Helicobacter pylori*: a review. *J Pak Med Assoc* 2013; 63:1528-33.
- Rodeghiero F, Stasi R, Gernsheimer T, Michel M, Provan D, Arnold DM, et al. Standardization of terminology, definitions and outcome criteria in immune thrombocytopenic purpura of adults and children: report from an international working group. *Blood* 2009; 113: 2386-93.
- Stasi R, Provan D. *Helicobacter pylori* and chronic ITP. *Hematology Am Soc Hematol Educ Program* 2008; 1: 206-11.
- Liebman HA, Stasi R. Secondary immune thrombocytopenic purpura. *Curr Opin Hematol* 2007; 14: 557-73.
- Frydman GH, Davis N, Beck PL, Fox JG. *Helicobacter pylori* Eradication in Patients with Immune Thrombocytopenic Purpura: A Review and the Role of Biogeography. *Helicobacter* 2015; 20: 239-51.
- Takechi T, Unemoto J, Ishihara M, Hosokawa T, Zushi N, Shiraishi T, et al. Idiopathic thrombocytopenic purpura associated with *Helicobacter pylori* infection. *Pediatr Int* 2006; 48: 76-8.
- Campuzano-Maya G. Hematologic manifestations of *Helicobacter pylori* infection. *World J Gastroenterol* 2014; 20: 12818-38.
- Stasi R, Sarpatwari A, Segal JB, Osborn J, Evangelista ML, Cooper N, et al. Effects of eradication of *Helicobacter pylori* infection in patients with immune thrombocytopenic purpura: a systematic review. *Blood* 2009; 113: 1231-40.
- Fock KM, Katelaris P, Sugano K, Ang TL, Hunt R, Talley NJ, et al. Second Asia-Pacific Consensus Guidelines for *Helicobacter pylori* infection. *J Gastroenterol Hepatol* 2009; 24: 1587-600.
- Goodnough LT, Nemeth E, Ganz T. Detection, evaluation, and management of iron-restricted erythropoiesis. *Blood* 2010; 116: 4754-61.
- Hershko C, Camaschella C. How I treat unexplained refractory iron deficiency anemia. *Blood* 2014; 123: 326-33.
- Monzon H, Forne M, Esteve M, Rosinach M, Loras C, Espinos JC, et al. *Helicobacter pylori* infection as a cause of iron deficiency anaemia of unknown origin. *World J Gastroenterol* 2013; 19: 4166-71.
- Queiroz DM, Harris PR, Sanderson IR, Windle HJ, Walker MM, Rocha AM, et al. Iron status and *Helicobacter pylori* infection in symptomatic children: an international multi-centered study. *PLoS One* 2013; 8: e68833.
- Zuberi BF, Afsar S, Qadeer R, Baloch, Quaihy MS, Kumar A, et al. Hemoglobin, ferritin, vitamin B12 and *Helicobacter pylori* infection: a study in patients underwent upper GI Endoscopy at Civil Hospital Karachi. *J Coll Physicians Surg Pak* 2007; 17: 546-9.
- Realdi G, Dore MP, Fastame L. Extradigestive manifestations of *Helicobacter pylori* infection—fact and fiction. *Dig Dis Sci* 1999; 44: 229-36.
- Ozkasap S, Yarali N, Isik P, Bay A, Kara A, Tunc B. The role of prohepcidin in anemia due to *Helicobacter pylori* infection. *Pediatr Hematol Oncol* 2013; 30: 425-31.
- Azab SF, Esh AM. Serum hepcidin levels in *Helicobacter pylori*-infected children with iron-deficiency anemia: a case-control study. *Ann Hematol* 2013; 92: 1477-83.
- Schwarz P, Kübler JA, Strnad P, Müller K, Barth TF, Gerloff A, et al. Hepcidin is localised in gastric parietal cells, regulates acid secretion and is induced by *Helicobacter pylori* infection. *Gut* 2012; 61: 193-201.
- Papagiannakis P, Michalopoulos C, Papalexli F, Dalampoura D, Diamantidis MD. The role of *Helicobacter pylori* infection in hematological disorders. *Eur J Intern Med* 2013; 24: 685-90.

21. Cohen SM, Petryk M, Varma M, Kozuch P, Ames ED, Grossbarda ML. Non-Hodgkin's lymphoma of mucosa-associated lymphoid tissue. *Oncologist* 2006; 11: 1100-17.
  22. Liu J, Wang F, Shi S. Helicobacter pylori Infection Increase the Risk of Myocardial Infarction: A Meta-Analysis of 26 Studies Involving more than 20,000 Participants. *Helicobacter* 2015; 20: 176-83.
  23. Lai CY, Yang TY, Lin CL, Kao CH. Helicobacter pylori infection and the risk of acute coronary syndrome: a nationwide retrospective cohort study. *Eur J Clin Microbiol Infect Dis* 2015; 34: 69-74.
  24. Kucukazman M, Yeniova O, Dal K, Yavuz B. Helicobacter pylori and cardiovascular disease. *Eur Rev Med Pharmacol Sci* 2015; 19: 3731-41.
  25. Kountouras J, Polyzos SA, Deretzi G, Katsinelos P, Kyriakou P. Helicobacter pylori infection and the risk for cardiovascular disease. *Eur J Intern Med* 2011; 22: e146-7
  26. Bourantas CV, Garcia-Garcia HM, Diletti R, Muramatsu T, Serruys PW. Early detection and invasive passivation of future culprit lesions: a future potential or an unrealistic pursuit of chimeras? *Am. Heart J* 2013; 165: 869-81.e4
  27. Izadi M, Fazel M, Sharubandi SH, Saadat SH, Farahani MM, Nasser MH, et al. Helicobacter species in the atherosclerotic plaques of patients with coronary artery disease. *Cardiovasc Pathol* 2012; 21: 307-11.
  28. Rožankovic PB, Huzjan AL, Cupic H, Bencic IJ, Bašić S, Demarin V. Influence of Caga-positive Helicobacter pylori strains on atherosclerotic carotid disease. *J Neurol* 2011; 258: 753-61.
  29. Wang ZW, Li Y, Huang LY, Guan QK, Xu DW, Zhou WK, et al. Helicobacter pylori infection contributes to high risk of ischemic stroke: evidence from a meta-analysis. *J Neurol* 2012; 259: 2527-37.
  30. Wasay M, Jafri W, Khealani B, Azam I, Hussaini A. Helicobacter Pylori gastritis and risk of ischaemic stroke. *J Pak Med Assoc* 2008; 58: 368-70.
  31. Chen BF, Xu X, Deng Y, Ma SC, Tang LQ, Zhang SB, et al. Relationship between Helicobacter pylori infection and serum interleukin-18 in patients with carotid atherosclerosis. *Helicobacter* 2013; 18: 124-8.
  32. Chen Y, Segers S, Blaser MJ. Association between Helicobacter pylori and mortality in the NHANES III study. *Gut* 2013; 62: 1262-9.
  33. Cardaropoli S, Rolfo A, Piazzese A, Ponzetto A, Todros T. Helicobacter pylori's virulence and infection persistence define pre-eclampsia complicated by fetal growth retardation. *World J Gastroenterol* 2011; 17: 5156-65.
  34. Franceschi F, Di Simone N, D'Ippolito S, Castellani R, Di Nicuolo F, Gasbarrini G, et al. Antibodies anti-Caga Cross React with Trophoblast Cells: A Risk Factor for Pre-Eclampsia? *Helicobacter* 2012; 17: 426-34.
  35. Faraji F, Zarinfar N, Zanjani AT, Morteza A. The effect of Helicobacter pylori eradication on migraine: a randomized, double blind, controlled trial. *Pain Physician* 2012; 15: 495-8.
-